



21/6/05 Bilateral AB $\left\{ \begin{array}{l} \text{(Rt) Group B (multifocal)} \\ \text{(L) Group E} \end{array} \right.$

Progression after cycle of HDCEV $\longrightarrow$ "

IAC done $\longrightarrow$ 3 mcs (Rt) eye

Last IAC $\longrightarrow$ 26/05/05

EVA $\longrightarrow$

RE $\longrightarrow$ Response not d.

LF $\longrightarrow$ Regressed ear, fish flesh regressed down

No formal complaints

Planned for repeat (IAC)

$\longrightarrow$ delayed $\longrightarrow$ (to inform)

NX $\longrightarrow$ 09/07/05 Wednesday

Handwritten signature and stamp: "Ideal School of Music, Nottingham" and "2005".

**Dr. Rajendra Prasad Centre for Ophthalmic Sciences
ALL INDIA INSTITUTE OF MEDICAL SCIENCES (AIIMS), New Delhi, 110029
Discharge Report
PROVISIONAL DISCHARGE CERTIFICATE**

NAME: Mr. Ravi Kumar Age: 28 years Sex: Male Address: A-287, Sector 14, Gurgaon, Haryana Mobile No.: 98765 43210 Date of Admission: 15/06/2015 Date of Discharge: 20/06/2015	STUDY: Pterygium Referral: 2 days before surgery Ref. by: Dr. Ravi Kumar Ref. to: Dr. Ravi Kumar Ref. from: Dr. Ravi Kumar	Dr. No.: A-287/2015 Department: O.P. Centre (Eye Clinic) Unit: Unit 15 Bed No.: 123	Drug Allergy: Nil
---	---	--	--------------------------

Ref. by: Dr. Ravi Kumar Ref. to: Dr. Ravi Kumar Ref. from: Dr. Ravi Kumar	Ref. to: Dr. Ravi Kumar Ref. from: Dr. Ravi Kumar
--	--

Ref. to: Dr. Ravi Kumar Ref. from: Dr. Ravi Kumar	Ref. to: Dr. Ravi Kumar Ref. from: Dr. Ravi Kumar
--	--

Ref. to: Dr. Ravi Kumar Ref. from: Dr. Ravi Kumar	Ref. to: Dr. Ravi Kumar Ref. from: Dr. Ravi Kumar
--	--



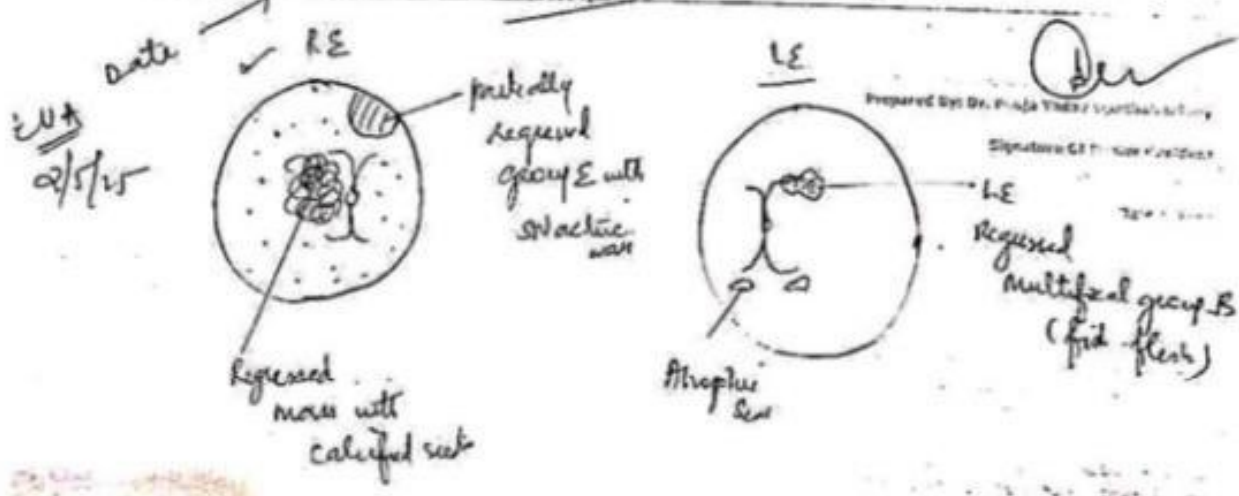

CSC on 22/4/25 -

10.8 > 11,190 < 1.52
ANC - 9140

USG - classroom - (N)



25/4 2.8 PM.

USG - (N) Study

11 > 10,500 < 2.22
ANC - 7900

1AC =
dependent to
be taken
on 20/4/25

O/E:

• antibody - (N)

• vitals (N)

unc R/n - WBC - 0
RBC - 0
45 - Seudo

U/Cup
RF7 - 11/0.18

Ca/PO₄ - 9.5/5.5

47 - (N)

CXR - (N)

AS - Conducted Sonds (N)

US - nmp

PA - Soft nodules
non-tender

wt - 12.5 kg

Plan: 1) Syt. Anomclaw - to continue
(22mg/5ml) 3.5ml v-v-v x 3 times
day

2) Cont. 1cm - SOS.

15/25

EVA done 1 unit 6

Dr Bhama / Dr N. Loni / Dr Abhishek

- Total chemo = 8 @
60 SDGPV + 20 HDCEV
(last 7/2/23) (last 15/5/24)
- IAC < (M) 4/11/24
(M+T) (12/2/25)



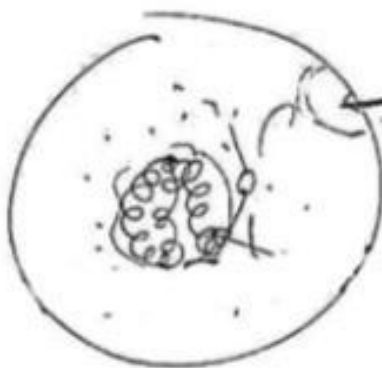

Active mass.
SN.
ingressed
calicified
seeds
Basis



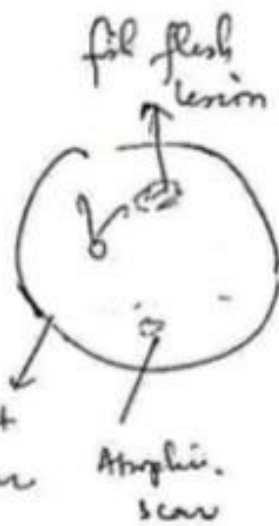

cf/w Dr. Loni

Repeat Double Day IAC
(Mer)

17/6/25

Endig
on f/u with page

[Signature]



अ० भा० आ० सं० अस्पताल / A.I.I.M.S. HOSPITAL
बहिरंग रोगी विभाग / Out Patient Department

अस्पताल में अन्दर धूम्रपान करना प्रोhibited / SMOKING IS PROHIBITED IN HOSPITAL PREMISES



आपका चिकित्सा विभाग

UHID: 106554987



Dept No: 2023003000651

रोगी का नाम / ROSHANI ROSHANI

D/O SUSHASH KUMAR
29 47140 / Faridkot
A-282 EKTA Vihar Block-A JALPUR EXT
SADARPUR DELHI INDIA
General Rx 0

कमरा / Room

C-209

Queue /

F26

Unit-III Paediatric

OPR-6

बहिरंग रोगी सं./O.P.D. Regn. No.

आयु
Age

पता/Address

रिपोर्ट/Diagnosis

दिनांक/Date

15/03/25

M/v on 24/03/25

10pm

For Urine

C.

आपका चिकित्सा विभाग



No: 2023003000651

रोगी का नाम / ROSHANI ROSHANI

D/O SUSHASH KUMAR
29 5A 250 / Faridkot
A-282 EKTA Vihar Block-A JALPUR EXT
SADARPUR DELHI INDIA

Queue /

C-209

F18

Unit-III, Paediatric

आयु/आयु/आयु



N/v - 30/4/2025

15/03/25

N/v → 09/04/25 Wednesday



For JST
www.aiims.edu

CLEAN AND GREEN ABMS / एम्स का यही संकेत

अंगदान-जीवन का बहुमूल्य उपहार / ORGAN DONATION - A GIFT OF LIFE

O.R.B.O., AIIMS, 26528350, 26593444, www.orbo.org Helpline - 1010 (24 hrs service)



Dr. Raksha Singh
DM Resident
Paediatric Oncology
AIIMS, New Delhi



AIIMS Hospital
www.aiims.edu

③ NIB^m SALINE NS 3ml
 ✓ — ✓ — ✓

→ NASOLUEN 2° BL nicht GIP

1) Symp. MAXTRA x 3 days
 5ml ✓ — ✓ — ✓

• Daroga Sign 26/4/2025
 ④ Pulsi nicht dick

N/V - 30/4/2025
 wid



nsion

gendering

To

ST optometry

ready ^{to} consider vision testing for this patient.

the decision on JAC / systemic chemotherapy / emulsion chemotherapy

Attended
St. P.O.

26/4/25 B/L RB $\left\{ \begin{array}{l} \textcircled{R} \text{ eye} - \text{multifocal} \\ \textcircled{L} \text{ eye} \end{array} \right.$

h/o recurrent abdominal pain / const pain -
 $\textcircled{L}$ side

Visual ER - 22/4

FEU - 2 day

a/w cough $\oplus$

. no FB

. no abd. distension

anxiety $\textcircled{+}$



22/4 $\rightarrow$ started
on Augmentin

VBG / LF / RFT.
... ..

4/3/25

(114.)

Ocular Prosthesis:

See 1 unit 6 (Pr of Behavioural Dr Lomax)
Dendrocygnes

Double Eng AC - 12/1/25
SUN TT 28/1/25 -
Tobal Schenck - last 11/2/25

- ② partially regressed pRB
- ③ Regressed multiple pRB

15/3/25
pRB IAC R/E

Low Vision Trial:



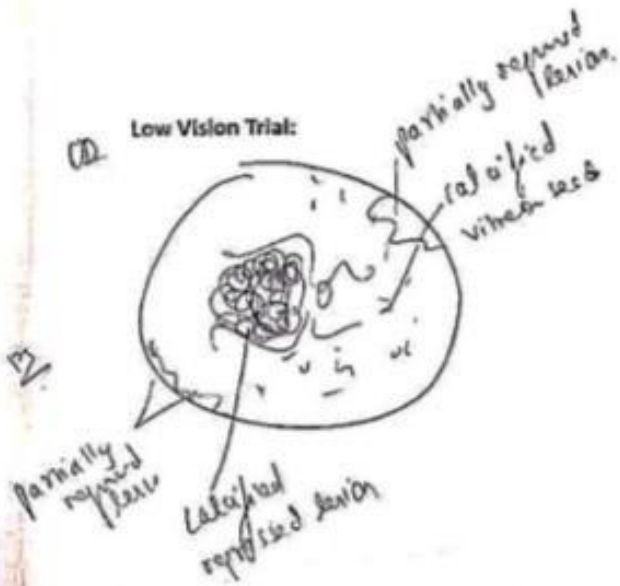

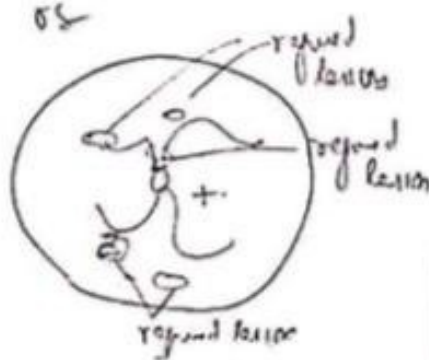

CIDW Dr Lomax

4th floor
PHDU

ADV: 6/5 - 210 mycin over x-scan

ADV: (R) Regent IAC (M+T)

(580257240)
Covers 12/25

DOA: 15/3/25
Ward 1A
7:30 AM

17/3/25
Ward 1A
2:10 AM

Dr. Raphael
Mack.

5/3/25

6/1 RB - (R) (M) (P) (S) (E)
① (R) (E)

→ progression of gas cycles CEV

* TAC done twice in flight
TTT done in 12 days

→ 6th IAC (AE)
done on
12/2/25

GUA (U12)

① → possibly regressed
② Regressed multifocal
for

* advised for (R) TAC
(M) (P) (S) (E)

4/3: b/c
↳ dysmorphic
multifocal

→ C/O ultrasound of Rt. upper right

No cyst / lymph

Play Pro. R S 50%

Adv

Adv

→ (R) (E) (M) (P) (S) (E)

AIMS FREE OCEANIC PHAN
W/ MEDICINE

NAME
DATE

5/3/25

1. Mupitium @ LATDS
X 7 days

d. potassium dye 1° by radiation
120

3. Sp. Urticaria (C) (S) (E)

3x100 X 50%

ब. रो. वि. कार्ड
OPD Card

दृष्टि

506 / 4957/25

अनुभाग व दिन
Section and Day
सुधवार व शनिवार VI

कमरा नंबर
Cabin No.

26 B

डॉ. राजेन्द्र प्रसाद
अ. म. आयु. सं.
Dr. Rajendra Prasad
A.J.M.S., New Delhi
यू.एच.आई.डी. सं.
UHID No.

DATE
VISED: 10/09/2021
Reg. No.: 20130050026031
Clinic. No.: 2023-00-64
ROSHANI
D.O. SUKHAR KUMAR

Doc. No.: 2111
Ocular No.: 2111
Ocular Onal.: 2111
VH-51
Room No.: 115

AGENCY: A-20 EKTA VISHAL BLOCK-A JAI PUR EXT BAGARPUR, DELHI
DICA

रोगी का नाम
Name of the
Rohani

दिनांक DATE	निदान DIAGNOSIS
	उपचार Treatment
3/23	C/DW NRC Unit 6 → (R) intraocular mass, enhancement ⊕ → NO ON / delval Extention → (L) small polypoidal like lesion near optic disc. → NO ON / delval Extention Enhancement ⊕ [BL IORB] Adv. 10-3-23 07:50 AM 8:00 AM Date for EVA RA clinic 2pm (142) At:

कृपया इस कार्ड को सुरक्षित रखें तथा अस्पताल में दिखाने के समय हर वक्त साथ लायें।
Kindly keep this Card safely and bring it on your follow-up visits.

1. धूमपान नियोध
2. कूड़ा कर्कट केवल कूड़ेदान में ही डालें
3. थूकिये नहीं
1. No Smoking
2. Use Dustbin
3. No Spitting

नोट - Breakfast at 9 am